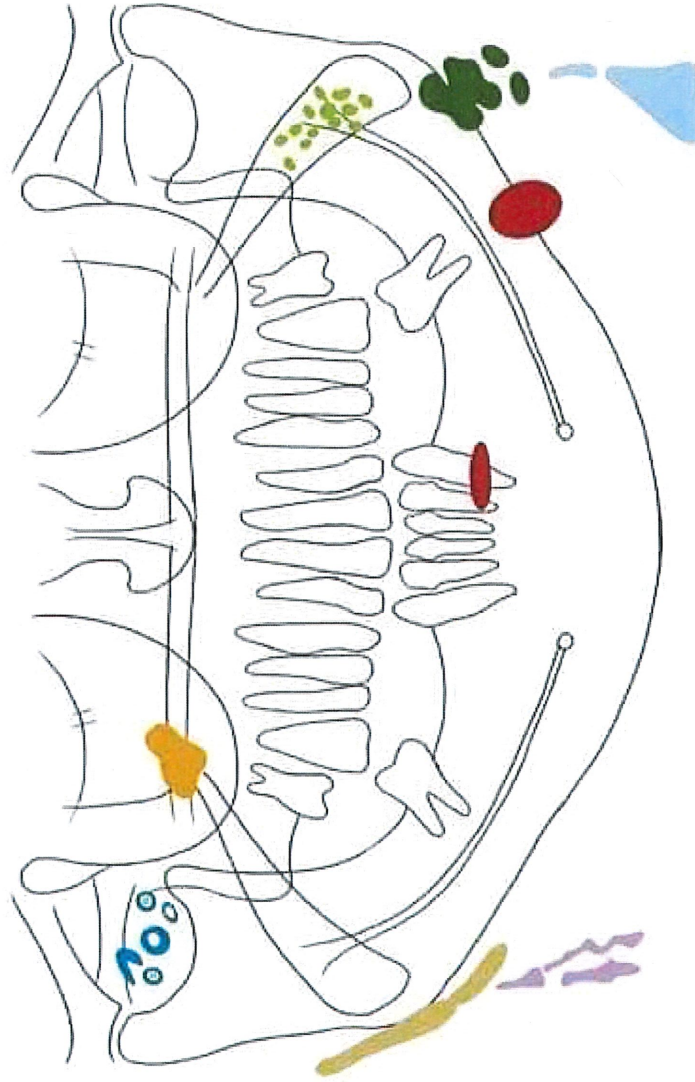




Phleboliths



Tricleous cartilage and thyroid cartilage



Calcified lymph nodes



Tonsilloliths



Calcified atheromatous plaque



Antrolith



Ossified stylohyoid ligament



Sialoliths

